CRYPTORCHIDISM

1. Labelled as XXX, a right / left orchidectomy specimen weighing X g is received, consisting of a testis measuring XXX cm and a spermatic cord measuring XXX cm.
2. Externally, no remarkable features are identified // a superficial lesion measuring X cm is identified, located X cm from the spermatic cord margin.
3. On sectioning, testicular parenchyma measuring XXX cm is identified, without well-defined lesions // a lesion measuring X cm with X characteristics is identified.
4. Representative sections are submitted as follows:
 - A1: spermatic cord margin.
 - A2 and A3: sections of testicular parenchyma.

POINTS TO CONSIDER

- Excision specimens of undescended testes, generally in paediatric patients. These lesions carry a certain risk of malignant transformation if not surgically treated.
- Measure and describe the external surface of the specimen.
- Section and describe the cut surface.
- Submit sections as follows:
 - Include the spermatic cord margin and representative sections of the spermatic cord.
 - Submit the testicular parenchyma entirely for exclusion of lesions.



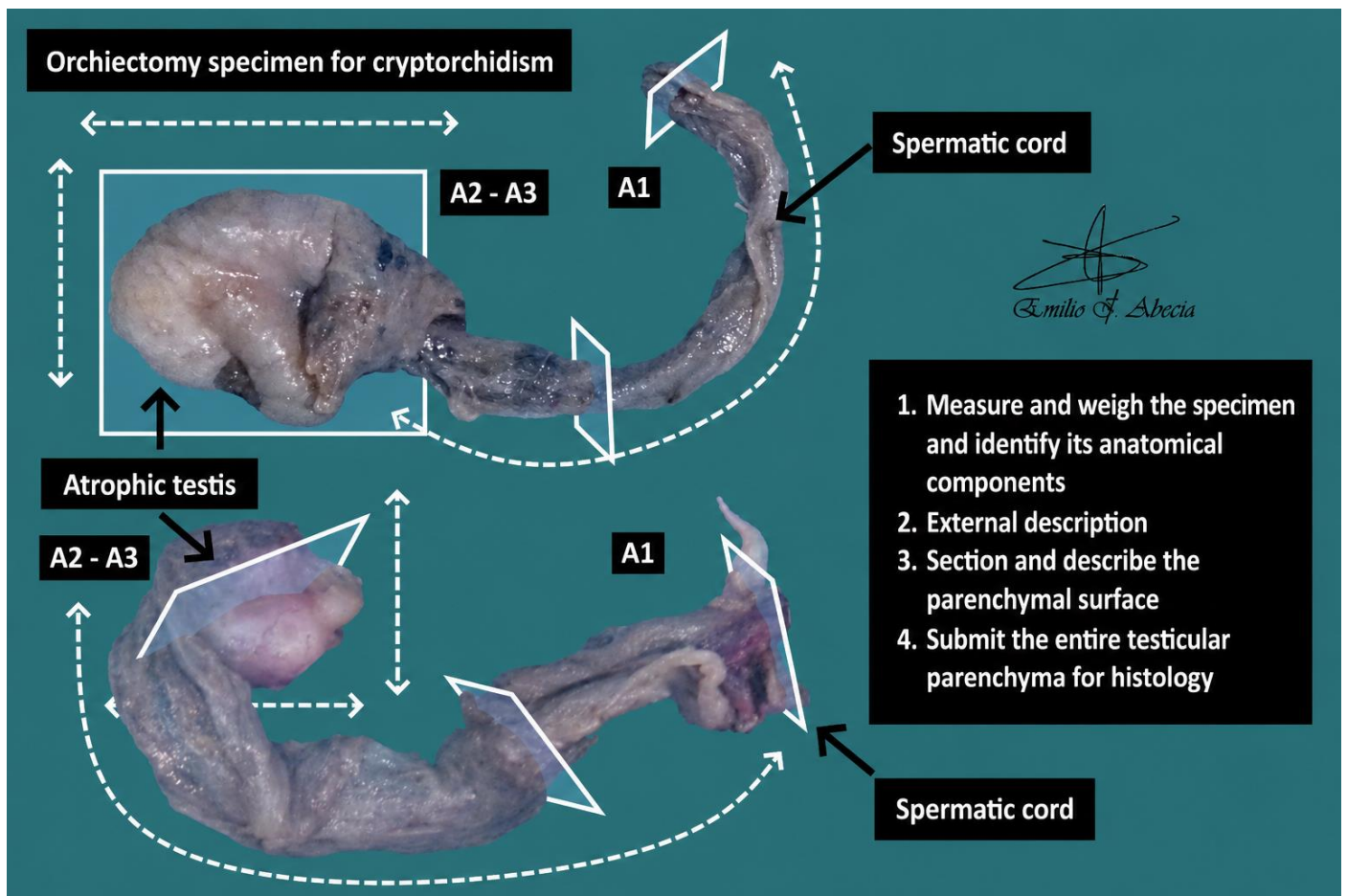

BIBLIOGRAPHY

- Cipriani N., Rose S. (2019). *Testis (GU & Renal)*. Gross Pathology Manual (University Of Chicago). Recuperado el 13 de Mayo de 2024: <https://voices.uchicago.edu/grosspathology/gu-renal/testis/>
- *Orchiectomy (Non-Neoplastic) (Genitourinary)*. Gross Manual. UCLA Health. Recuperado el 13 de Mayo de 2024: <https://www.uclahealth.org/sites/default/files/documents/56/orchiectomy-non-neoplastic-022223.pdf?f=44d987d5>
- Lemos, M. B., & Okoye, E. (2019). *Atlas of Surgical Pathology Grossing*. Springer Nature Switzerland AG. <https://link.springer.com/book/10.1007/978-3-030-20839-4>
- Susan C. Lester, French, C. A., & Curtis, S. G. (2010). *Manual of Surgical Pathology: Expert Consult* (ed. 3). Elsevier. <https://www.sciencedirect.com/book/9780323065160/manual-of-surgical-pathology>
- Shameem Shariff. (2019). *Fundamentals of Surgical Pathology* (ed.2). Jaypee Brothers Medical Publishers. <https://www.jaypeedigital.com/book/9789388958967>
- Westra, W. H., Ralph H. Hruban, Timothy H. Phelps, & Christina Iacson. (2003). *Surgical Pathology Dissection: An Illustrated Guide* (ed.2). Springer. <https://link.springer.com/book/10.1007/b97473>

DISCLAIMER

The image and text are provided for illustrative purposes only. The tissue sections submitted and the description provided will depend on the individual specimen characteristics, the clinical diagnostic suspicion, the experience of the dissector, and the institutional guidelines of the laboratory.

This document has been translated from the original Spanish version using AI-based tools. The text may contain typographical errors or inaccurate translations.

